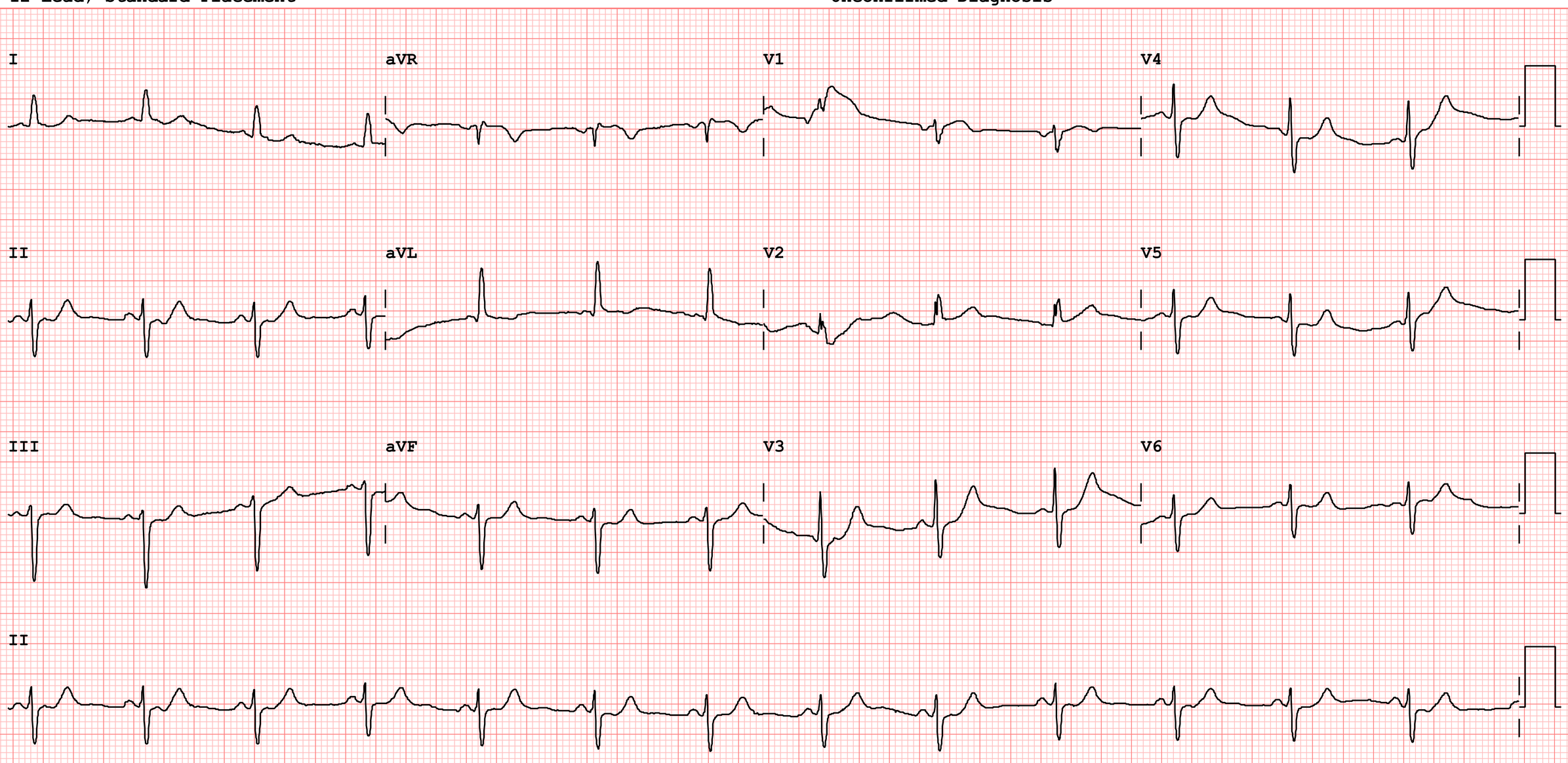
SK ASGARALI 16/10/2020 13:07:56

60 Years Male SRINIVASA HEART CENTRE,HNK,WGL.

Rate	79	. SINUS RHYTHM.....normal P axis, V-rate 50- 99
RR	759	. SHORT PR INTERVAL.....PR <110mS
PR	104	. LEFT ANTERIOR FASCICULAR BLOCK.....axis(240,-40), init forces inf
QRSD	83	. ABNORMAL R-WAVE PROGRESSION, EARLY TRANSITION.....QRS area>0 in V2
QT	364	
QTcB	418	
QTcF	399	
--AXIS--		
P	61	
QRS	-51	
T	66	

- ABNORMAL ECG -

12 Lead; Standard Placement Unconfirmed Diagnosis



Device: Speed: 25 mm/sec Limb: 10 mm/mV Chest: 10.0 mm/mV F 60~ 0.15-150 Hz 100B CL P?